TEST BANK



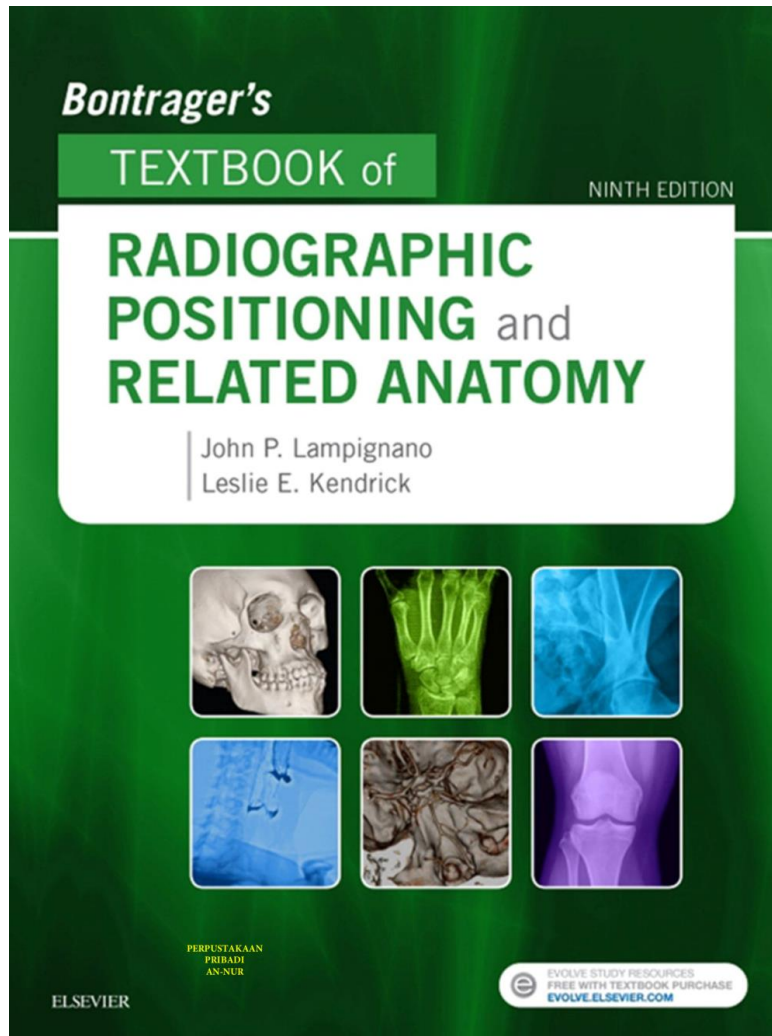

BONTRAGER'S TEXTBOOK OF
RADIOGRAPHIC POSITIONING AND
RELATED ANATOMY 9TH EDITION
LAMPIGNANO

BONTRAGER'S TEXTBOOK OF RADIOGRAPHIC POSITIONING AND RELATED ANATOMY 9TH EDITION LAMPIGNANO TEST BANK

This is Test Bank that Contains a Pool of Test Questions and Answers from Each Chapter of the book to help you prepare and study better for Exams Bontrager's Textbook of Radiographic Positioning and Related Anatomy, 9th Edition Lampignano, Kendrick

Table of Contents:

Chapter 1. Terminology, Imaging and Positioning Principles
Chapter 2. Chest
Chapter 3. Abdomen
Chapter 4. Upper Limb
Chapter 5. Humerus and Shoulder Girdle
Chapter 6. Lower Limb
Chapter 7. Femur and Pelvic Girdle
Chapter 8. Cervical and Thoracic Spine
Chapter 9. Lumbar Spine, Sacrum, and Coccyx
Chapter 10. Bony Thorax — Sternum and Ribs
Chapter 11. Cranium, Facial Bones, and Paranasal Sinuses
Chapter 12. Biliary Tract and Upper Gastrointestinal System
Chapter 13. Lower Gastrointestinal System
Chapter 14. Urinary System and Venipuncture
Chapter 15. Trauma, Mobile, and Surgical Radiography
Chapter 16. Pediatric Radiography
Chapter 17. Angiography and Interventional Procedures
Chapter 18. Computed Tomography
Chapter 19. Special Radiographic Procedures
Chapter 20. Diagnostic and Therapeutic Modalities

Chapter 01: Terminology, Positioning, and Imaging Principles

Lampignano: Bontrager's Textbook of Radiographic Positioning and Related Anatomy, 9th Edition

MULTIPLE CHOICE

1. What type of tissue binds together and supports the various structures of the body?
 - a. Epithelial
 - b. Connective
 - c. Muscular
 - d. Nervous

ANS: B REF: 3

2. The lowest level of structural organization in the human body is the _____ level.
 - a. molecular
 - b. cellular
 - c. chemical
 - d. atomic

ANS: C REF: 3

3. What type of tissue covers internal and external surfaces of the body?
 - a. Muscular
 - b. Connective
 - c. Nervous
 - d. Epithelial

NURSINGTB.COM

ANS: D REF: 3

4. How many individual body systems comprise the human body?
 - a. 22
 - b. 13
 - c. 10
 - d. 8

ANS: C REF: 3

5. How many separate bones are found in the adult human body?
 - a. 181
 - b. 215
 - c. 206
 - d. 236

ANS: C REF: 4

6. Which system of the human body is responsible for the elimination of solid waste?
 - a. Circulatory
 - b. Respiratory
 - c. Urinary
 - d. Digestive

ANS: D REF: 4

7. Which of the following systems of the human body includes all ductless glands of the body?
- Endocrine
 - Integumentary
 - Muscular
 - Glandular

ANS: A REF: 6

8. Which of the following body systems helps to regulate body temperature?
- Circulatory
 - Urinary
 - Endocrine
 - Nervous

ANS: A REF: 7

9. Which of the following bones is part of the axial skeleton?
- Radius
 - Hip bone
 - Clavicle
 - Sternum

ANS: D REF: 7

10. How many bones are there in the adult axial skeleton?
- 206
 - 80
 - 54
 - 126

NURSINGTB.COM

ANS: B REF: 7

11. What is the name of the small oval-shaped bone found in tendons?
- Wormian
 - Tendinous
 - Irregular
 - Sesamoid

ANS: D REF: 8

12. Which of the following bones is classified as a long bone?
- Carpal bone
 - Scapula
 - Cranium
 - Humerus

ANS: D REF: 8

13. What is the name of the dense fibrous membrane that covers bone?
- Cancellous portion

- b. Periosteum
- c. Diploë
- d. Medullary portion

ANS: B REF: 9

14. Which of the following bones is classified as a short bone?

- a. Vertebrae
- b. Phalanges (toes)
- c. Scapulae
- d. Carpal (wrist bones)

ANS: D REF: 9

15. Which of the following is a secondary growth center for endochondral ossification?

- a. Diaphysis
- b. Epiphyses
- c. Metaphysis
- d. Articular cartilage

ANS: B REF: 10

16. Which aspect of the long bones is responsible for the production of red blood cells?

- a. Compact bone
- b. Periosteum
- c. Medullary cavity
- d. Spongy or cancellous bone

ANS: D REF: 10 NURSINGTB.COM

17. Examples of “flat” bones are the:

- a. calvaria, ribs, scapulae, and sternum.
- b. ribs, sternum, patella, and ilia of pelvis.
- c. sternum, scapulae, ilia of pelvis, and base of cranium.
- d. sternum and ilia of pelvis only.

ANS: A REF: 9

18. What is the primary center for bone growth termed?

- a. Epiphyses
- b. Diaphysis
- c. Metaphysis
- d. Epiphyseal plate

ANS: B REF: 10

19. Which of the following is NOT a functional classification of joints?

- a. Synarthrosis
- b. Amphiarthrosis
- c. Cartilaginous
- d. Diarthrosis

ANS: C REF: 11

20. The structural term for a freely movable joint is:
- fibrous.
 - cartilaginous.
 - synovial.
 - gomphosis.

ANS: C REF: 11

21. Which of the following joints displays flexion and extension type of movement primarily?
- Pivot
 - Ellipsoidal
 - Saddle
 - Ginglymus

ANS: D REF: 13

22. Which of the following joints is NOT a synovial joint?
- Skull suture
 - Elbow joint
 - Hip joint
 - Proximal radioulnar joint

ANS: A REF: 12 |14

23. Which of the following is classified as a saddle (sellar) joint?
- Ankle joint
 - Temporomandibular joint
 - Knee joint
 - Intercarpal joint

ANS: A REF: 13

24. Which of the following is classified as a bicondylar joint?
- Shoulder joint
 - Temporomandibular joint
 - First and second cervical vertebra joint
 - Distal radioulnar joint

ANS: B REF: 14

25. An upright position with the arms abducted, palms forward, and head forward describes the _____ position.
- anteroposterior (AP)
 - decubitus
 - anatomic
 - oblique

ANS: C REF: 10

26. A representation of the patient's anatomic structures that can be obtained, viewed, manipulated, and stored digitally is the definition for:
- radiographic film.

- b. radiography.
- c. radiographic image.
- d. radiographic examination.

ANS: C REF: 16

27. The vertical plane that divides the body into equal right and left halves describes the _____ plane.
- a. coronal
 - b. median or midsagittal
 - c. longitudinal
 - d. horizontal

ANS: B REF: 17

28. A longitudinal plane that divides the body into equal anterior and posterior parts is the _____ plane.
- a. midcoronal
 - b. midsagittal
 - c. horizontal
 - d. oblique

ANS: A REF: 17

29. Which of the following terms describes the sole of the foot?
- a. Palmar
 - b. Dorsum
 - c. Volar
 - d. Plantar

NURSINGTB.COM

ANS: D REF: 18

30. Which term describes the back or posterior aspect of the hand?
- a. Dorsum pedis
 - b. Dorsum manus
 - c. Palmar
 - d. Volar

ANS: B REF: 18

31. A position in which the head is lower than the feet is:
- a. Trendelenburg.
 - b. lithotomy.
 - c. Fowler.
 - d. recumbent.

ANS: A REF: 20

32. Which term describes lying down in any position?
- a. Horizontal
 - b. Fowler
 - c. Recumbent
 - d. Anatomic